## Ischemic stroke in childhood and adolescence: Early detection and acute treatment

Alja Kavčič,<sup>1</sup> Zvonka Rener Primec,<sup>1</sup> Mirjana Perković Benedik,<sup>1</sup> Nuška Pečarič Meglič,<sup>2</sup> Damjan Osredkar<sup>1</sup>

#### Abstract

Stroke in childhood is a rare but important cause of neurological disability in children. Due to the development and availability of neuroradiological investigations childhood stroke can be recognized earlier. Aetiology and risk factors of stroke in childhood differ largely from stroke in adulthood, as do causes in the neonatal period from those in childhood. The most frequent risk factors for arterial ischaemic stroke in childhood and adolescence are arteriopathies, congenital heart diseases and thrombophilias. There can be more than one risk factor involved. Clinical presentation of stroke is diverse, and diagnosis is often delayed. Not only can stroke lead to a loss of certain brain functions, it may also have devastating consequences for a child's development.

Due to the importance of early detection, this article focuses on major risk factors and different clinical presentations of ischaemic stroke in children. To minimize the damage and to provide better outcomes, we outline recent guidelines for acute management of paediatric stroke. Recommendations regarding stroke management in this article are intended for paediatric population from one month to including 18 years of age.

**Cite as:** Kavčič A, Rener Primec Z, Perković Benedik M, Pečarič Meglič N, Osredkar D. [Ischemic stroke in childhood and adolescence: Early detection and acute treatment]. Zdrav Vestn. 2019;88(3–4):184–96.

DOI: 10.6016/ZdravVestn.2802

## **1** Introduction

Stroke is the consequence of damage to brain cells by a vascular cause (1). It is divided into ischaemic stroke and haemorrhagic stroke. Ischaemic stroke (IS) is a sudden focal disturbance of blood supply to the brain, which leads to irreversible ischaemia of the brain tissue. When the ischaemia is transient or reversible, we speak of a transient ischaemic attack (TIA). The neurological signs in TIA have an acute onset and resolve without permanent sequelae (2). Haemorrhagic stroke (HS) refers to any intraventricular, intraparenchymal or subarachnoid haemorrhage that is not the consequence of an injury (3,4). In contrast to the adult population, where IS accounts for the majority of stroke cases, the incidence rates of IS and HS in the paediatric period are comparable (5). A special category of stroke is venous sinus thrombosis, which may cause ischaemia and/or in-

<sup>1</sup> Department of Child, Adolescent and Developmental Neurology, Division of Paediatrics, University Medical Centre Ljubljana, Ljubljana, Slovenia

<sup>2</sup> Institute of Radiology, University Medical Centre Ljubljana, Ljubljana, Slovenia

Correspondence:

Damjan Osredkar, e: damjan.osredkar@ kclj.si

#### Key words:

stroke; children; etiology; risk factors; clinical presentation; acute management

Received: 13. 2. 2018 Accepted: 17. 1. 2019 tracerebral haemorrhage (1). Venous sinus thrombosis is rare in children; it occurs most frequently in association with thrombophilia, other potential causes being anaemia, dehydration and chronic diseases (3,6).

The risk of stroke (ischaemic and haemorrhagic) is highest in the first month of life, the incidence in newborns is comparable to that in adults (7,8). The risk factors for stroke in the newborn period differ from those in later life. Paediatric stroke refers to the age group from the 28th day to the completed 18th year of life and is dealt with separately.

After the newborn period, IS incidence in the paediatric population in the developed world is between 2 and 8 cases/100,000 children per year (average 2.3/100,000 children per year). IS ranks among the 10 leading causes of mortality in children (9,10). Between 50 % and 80 % of paediatric IS survivors have lifelong neurological deficits in the form of motor and cognitive disabilities (11).

In as many as two thirds of cases, IS has a sudden onset in a previously healthy child; only 25 % of children with IS suffer from a condition that represents an increased risk, e.g. congenital heart disease. The causes of IS in children and adolescents are as a rule different than in adults, but the clinical picture in adolescents is the same as in adults, whereas in a small child, the symptoms and signs may be concealed (3,5,6).

The diagnosis of IS in the paediatric period may be delayed because of low awareness of childhood stroke in the general public and among primary care physicians. Moreover, the clinical presentation in children, especially younger ones, may be different compared with adults (12-16).

In Slovenia, on average 5 children are treated for IS per year (17). According to the distribution of work among hospitals adopted in 2011, all children with IS are treated at the Department of Child, Adolescent and Developmental Neurology of the University Children's Hospital in Ljubljana. Therefore, any suspicion of IS in a child requires prompt consultation with the paediatric neurologist on call at the University Children's Hospital in Ljubljana, who can be reached at the phone number o1 522 7146 during regular working hours, or through the Hospital's emergency service (phone number o1 522 8857) at other times.

## 2 Causes and risk factors for the development of IS in children and adolescents

The risk factors for IS in childhood differ significantly from those in the adult population. The most common risk factors in adults, namely atherosclerosis, arterial hypertension, metabolic syndrome and diabetes, play a negligible role in the paediatric period (3,14,18). Two thirds of IS cases in childhood and adolescence are the consequence of various arteriopathies and congenital heart diseases, followed by acquired or congenital thrombophilias, acute or chronic systemic diseases, infections, malignant diseases, haemoglobinopathies etc. (6,9,14). Often several factors are involved simultaneously (19). The risk factors and causes of IS are summarized in Table 1.

#### 3 Clinical picture

Ischaemic stroke is characterized by a rapidly evolving clinical picture of focal and/or global cerebral dysfunction, although in rare cases, IS can be clinically silent (16). In children under 3 years of age, the clinical picture in the acute phase is dominated by nonspecific

Causes		
Arteriopathies	<ul> <li>Inflammatory and immune-mediated:</li> <li>Focal cerebral arteriopathy: <ul> <li>post-VZV arteriopathy,</li> <li>transient angiopathy,</li> </ul> </li> <li>Primary CNS vasculitis</li> <li>Secondary CNS vasculitis; SLE, PAN, IBD, Takayasu arteritis</li> <li>Infectious: Lyme disease, coxsackie viruses, influenza A, enteroviruses, parvovirus B19, mycoplasmosis, bacterial or tuberculous meningitis, HIV.</li> <li>Other: <ul> <li>arterial dissection,</li> <li>moyamoya disease,</li> <li>post-radiation vasculopathy,</li> <li>reversible segmental cerebral vasospasm,</li> <li>genetic: COL4A1,</li> <li>connective tissue diseases (Marfan sindrom, Ehlers-Danlos syndrome),</li> <li>neurofibromatosis type 1,</li> <li>trisomy 21.</li> </ul> </li> </ul>	
Cardiovascular diseases	Cardiac surgery/procedures (especially within the past 72 h), ECMO Congenital heart diseases with right-to-left shunt and cyanosis Bacterial endocarditis, myocarditis Severe ventricular dysfunctiion Cardiomyopathy Atrial septal aneurysm Atrial septal defect Heart valve disease Patent foramen ovale Venous thrombosis + right-to-left shunt	
Thrombophilias	Factor V Leiden Hyperlipoproteinaemia A Prothrombin 20210A mutation Methylenetetrahydrofolate reductase deficiency Hyperhomocysteinaemia Protein S or C deficiency Antithrombin III deficiency Antiphospholipid syndrome, lupus anticoagulants, anti-cardiolipin antibodies Sticky platelet syndrome	
Haematological conditions	Sideropenic anaemia Sickle cell anaemia Leukaemia Haemolytic uremic syndrome Immune thrombocytopenic purpura Thrombotic thrombocytopenic purpura	
Medicines, drugs	Oral contraceptives Chemotherapy (L-asparginase) Cocaine, methamphetamines Triptans, ergot alkaloids	
Other	Migraine Congenital metabolic diseases: Fabry disease, homocystinuria, mitochondrial diseases Fever > 48 h, sepsis, shock, dehydration, acidosis, hypoxia	

#### Table 1: Aetiology of childhood ischaemic stroke (3,19-25).

CNS – central nervous system, SLE – systemic lupus erythematosus, PAN – polyarteritis nodosa, IBD – inflammatory bowel disease, ECMO – extracorporeal membrane oxygenation

symptoms and signs, such as vomiting, irritability, epileptic seizures and impairment of consciousness, while focal neurological deficits are only vaguely pronounced (16).

On the basis of the clinical picture alone, it is impossible to distinguish an IS from an AS, and it is often difficult to distinguish an IS from certain non-vascular neurological states. In a number of studies by different authors, the diagnostic evaluation of children with a suspected stroke revealed that 20 % had conditions resembling stroke, i.e. stroke mimics, such as migraine, CNS infection, epilepsy, poisoning, metabolic disorders, brain tumours, psychiatric diseases etc. (18,26,27).

Just like in adults, a helpful tool for early recognition of stroke in the paediatric population is the acronym FAST (Face, Arm, Speech, Time) (27,28), which covers the most frequent clinical manifestations of stroke, such as aphasia, hemiparesis and facial asymmetry, and stresses the importance of rapid action. However, the absence of such clinical signs does not rule out a stroke.

According to the findings of numerous studies, summarized in the 2017 British guideline (20), the clinical picture of IS in children over 3 years of age does not differ significantly from that of HS; the most frequent manifestations in both categories are:

- focal neurological signs,
- epileptic seizures, and
- headache.

Other possible manifestations of stroke in children are:

- changes in mood and behaviour (ranging from irritability in younger children to more complex cognitive changes in older ones),
- disorders of balance and coordination (dizziness, ataxia),
- nausea and vomiting
- neck pain, and
- signs of raised intracranial pressure (impairment of consciousness - from somnolence to coma, bulging anterior fontanel, setting sun phenomenon, papilloedema).

**Table 2:** Advantages and drawbacks of MR and CT in the diagnosis of ischaemic stroke. The Table is adapted from foreign literature (15,30-34).

	Advantages	Drawbacks
MR	<ul> <li>High sensitivity for acute ischaemia</li> <li>Ability to assess vascular status</li> <li>Presence/absence of diffusion-perfusion mismatch and possible inflammatory changes</li> <li>Exclusion or confirmation of stroke mimics (demyelinating disease, encephalitis, tumours)</li> </ul>	<ul> <li>Limited accessibility</li> <li>Long duration of examination</li> <li>Need for sedation</li> </ul>
СТ	<ul><li>Greater accessibility</li><li>Fast examination</li><li>Good detection of intracranial haemorrhage</li></ul>	<ul> <li>Ionizing radiation</li> <li>Limited sensitivity for acute ischaemia</li> <li>Low sensitivity for differential diagnosis of stroke</li> </ul>

In the management of a child with a suspected stroke, we must be aware that the symptoms and signs may vary widely depending on age, location of the affected vessels, and function of the damaged brain tissue.

#### **4** Diagnostic evaluation

History and clinical examination: The history should focus on recent infections (varicella in the past year), vaccinations, autoimmune diseases, vascular diseases, family history of stroke or venous

In the management of a child with a thrombosis. On clinical examination, we spected stroke, we must be aware that look for dysmorphic characteristics and esymptoms and signs may vary widely neurocutaneous lesions.

Urgent blood investigations: These comprise a complete blood count (including blood film and reticulocytes), iron and transferrin levels, blood electrolytes, coagulation tests, basic biochemical tests (CRP, ESR, transaminases, urea and creatinine), and additional tests as required (Table 3).

Brain imaging: The gold standard for establishing the diagnosis and identifying the type of IS is magnetic resonance

Table 3: Diagnostic protocol for the management of children with ischaemic stroke.

## Diagnostic protocol for the management of children and adolescents with ischaemic stroke

Neuroradiological investigations: MR + MRA of head and neck vessels

Blood tests:

- complete blood count, CRP, erythrocyte sedimentation rate
- basic tests of haemostasis, D-dimer, fibrinogen level
- activated protein C resistance (APC resistance)
- protein C activity
- molecular genetic testing for factor V Leiden gene mutation and prothrombin gene mutation
- free and total protein S
- anti-thrombin III (AT III) activity
- coagulation factor VII, VIII and XII determination
- plasminogen activity
- lupus anticoagulants and anti-cardiolipin antibodies

**Biochemical investigations** 

- plasma (and CSF) lactate level(s)
- plasma ammonium ion level
- plasma urate level
- plasma amino acid analysis
- urine organic acid analysis
- plasma homocysteine and MTHFR gene mutation analysis
- lipid analysis (lipoprotein (a), cholesterol)

Microbiological investigations of blood and CSF (VZV), serological tests for Borrelia burgdorferi and other pathogens, based on the clinical picture

#### ECG, EEG

#### TTE.

Contrast-enhanced TCD for detection of right-to-left shunt with Valsalva manoeuvre

CRP – C reactive protein, MTHFR – methylenetetrahydrofolate reductase, ECG – electrocardiogram, EEG – electroencephalogram, TTE – transthoracic echocardiography, TCD – transcranial Doppler sonography. The tests are performed gradually over several days. Urgent investigations are listed in the first part of this chapter.

tomography (MR). When intracranial haemorrhage is suspected, an emergency computed tomography (CT) head scan should be performed (20,29,30). Table 2 summarizes the advantages and shortcoming of the two diagnostic imaging investigations.

The guidelines recommend MR to be used as the initial examination in every child with suspected stroke within an hour of admission for treatment (20,30). If MR is not available, emergency CT and CT angiography (CTA) are performed to rule out possible intracranial haemorrhage. If changes suggestive of ischaemia are visible on CT, MR is performed as soon as possible in order to more accurately assess the condition. In case of a negative CT scan, we also perform MR imaging (as a rule within 24 hours) and magnetic resonance angiography (MRA), which must include vessels from the aortic arch to the vertex. If only computed tomographic angiography (CTA) is at our disposal, this investigation should be equally extensive (20,30). MR imaging examination in the diagnosis of IS includes axial T2-weighted imaging and coronal fluid attenuated inversion recovery (FLAIR) imaging, sagittal T1-weighted imaging, diffusion-weighted imaging (DWI) in three planes, and gradient echo (GRE) imaging. The mismatch of abnormalities between DWI and perfusion-weighted imaging (PWI) is used to identify potentially salvageable brain tissue (35). If the above-mentioned investigations fail to clearly define the vascular lesion, digital subtraction angiography (DSA) is undertaken following consultation with a paediatric interventional radiologist (20).

Further diagnostic evaluation is aimed at identifying the risk factors and causes of an ischaemic stroke. Table 3 presents the diagnostic protocol for children with IS used at the Department of

Child, Adolescent and Developmental Neurology, University Children's Hospital Ljubljana, which allows timely recognition of risk factors and selection of appropriate therapeutic measures (19,24).

### 5 Recommendations for acute therapeutic management

Because of the diverse aetiology, the management of a child with IS is always multidisciplinary, requiring paediatric neurologists to cooperate with other specialists, e.g. neuroradiologists, vascular neurologists, paediatric haematologists, paediatric cardiologists, paediatric immunologists, and neurosurgeons.

The planning of acute phase care for a child with IS in Slovenia is coordinated by the paediatric neurologist on call at Children's Hospital in Ljubljana, who may, for more efficient organization of treatment, also consult the adult neurologist accessible on the phone number of the telestroke service.

# **5.1 Thrombolysis and thrombectomy**

The established acute phase treatment for ischaemic stroke in adults within the therapeutic window is dissolution (thrombolysis) or mechanical removal of the blood clot (thrombectomy). Thrombolysis is performed using the drug Alteplase, a recombinant tissue plasminogen activator (rtPA). The optimal doses of rtPA for the acute treatment of IS in different age groups of children have not been determined because the randomized studies performed in the paediatric population so far, as well as the number of study participants have been inadequate. Moreover, the safety of this treatment and its outcome in children have not been adequately researched. Thus, thrombolysis has not become part of the standard care of children with IS (28,31,36,37), although various recent recommendations, based on smaller studies and expert clinical experience (26,36,38), allow the possibility of thrombolytic treatment for childhood IS, provided that the criteria for its use are fulfilled (20,39). Due to the shortage of data on children, some criteria for thrombolysis are the same as in adults, e.g. administration within 4.5 hr after the onset of symptoms or signs of IS (20,26). The following conditions must also be met:

- age over 2 years,
- presence of focal neurological signs,
- image-proven reversible ischaemia with no signs of intracranial haemor-rhage,
- consciousness level below A on the AVPU scale (Alert Voice Pain Unresponsive).

The contraindications to thrombolysis are listed in Table 4.

As the optimal rtPA doses for children are as yet unknown, most centres use the same doses as in adults. The total dose is 0.9 mg/kg, of which 10 % is administered as an initial intravenous bolus over 1 minute, followed by the remaining 90 % infused intravenously over 1 hour. The patient's vital functions, especially arterial pressure, should be monitored (26,36).

Mechanical revascularization or thrombectomy is a research-supported treatment for ischaemic stroke in adults with anterior cerebral artery occlusion within 6 hours after symptom onset (42). In the paediatric population, thrombectomy is not used routinely for the present, since data on its use and outcome are relatively scarce.

# 5.2 Platelet anti-aggregation therapy

In the absence of contraindications, treatment with acetylsalicylic acid is started within 24 hours after diagnosis at a dose of 5 mg/kg to a maximum dose of 300 mg daily. If thrombolysis is undertaken, treatment with acetylsalicylic acid is postponed for 24 hours. After 14 days of high-dose acetylsalicylic acid therapy, the dosage can be reduced to 1-3mg/kg to a final dose of 75 to 100 mg per day (20,39,43). The contraindications to acetylsalicylic acid therapy are blood coagulation disorders, thrombocytopenia, intracranial haemorrhage, active gastrointestinal bleeding, known allergy to acetylsalicylic acid, and increased risk of Reye's syndrome in the presence of liver or kidney disease, inborn metabolic disease, and current infection with influenza virus or varicella-zoster virus. In such cases, other anti-aggregants (e.g. clopidogrel) can be used (43). With regard to the aetiology of IS, the appropriateness of anticoagulant, immunosuppressive and antimicrobial therapy also warrants consideration.

#### 5.3 Anticoagulant therapy

Among arteriopathies in children and young adults, a major cause of IS is cervical or cerebral artery dissection, which should be considered especially in patients with a history of trauma to the head or neck region. If IS is the consequence of dissection, anticoagulant therapy with low-molecular-weight heparin should be administered for at least 6 weeks (20,39).

Anticoagulant therapy is usually instituted also in suspected or confirmed cardioembolism. The treatment lasts at least 3 months and, especially in complex heart defects, the type of anticoagulant therapy is determined in patent foramen ovale, especially in the consultation with cardiologists and haematologists (20,39). A special subgroup comprises cardioembolisms through a the oval window is possible (39,44).

presence of a prothrombotic condition. In such a case, transcatheter closure of

Table 4: Contraindications to thrombolysis in paediatric ischaemic stroke. The Table is adapted from foreign literature (26,40,41).

Contraindications to thrombolysis			
History	<ul> <li>Absolute:</li> <li>more than 4.5 hr since symptom onset,</li> <li>unknown time of symptom onset,</li> <li>prior stroke, major head injury or intracranial surgery within the past 3 months,</li> <li>prior intracranial haemorrhage, known arteriovenous malformation or aneurysm,</li> <li>known allergy to rtPA.</li> </ul>		
	<ul> <li>Relative:</li> <li>arterial puncture at non-compressible site or lumbar puncture within previous 7 days,</li> <li>surgical procedure or biopsy within previous 10 days,</li> <li>gastrointestinal or urinary bleeding within 21 days,</li> <li>previously diagnosed primary angiitis of the central nervous system (CNS) or secondary CNS vasculitis,</li> <li>malignancy or specific oncologic treatment within the past month.</li> </ul>		
Patient factors	<ul> <li>Absolute:</li> <li>systolic pressure &gt; 15 % above the 95th percentile for age,</li> <li>severe blood coagulation disorder (mild forms are not a contraindication),</li> <li>patient would decline blood transfusion if indicated.</li> </ul>		
	<ul><li>Relative:</li><li>clinical presentation of myocardial infarction or pericarditis that requires prior evaluation by cardiology.</li></ul>		
IS aetiology	<ul> <li>Relative:</li> <li>endocarditis, sickle-cell anaemia, embolisms (fat, air), Moyamoya disease, primary CNS vasculitis or secondary vasculitis (except focal cerebral arteriopathy).</li> </ul>		
Brain imaging	<ul> <li>Absolute:</li> <li>acute intracerebral haemorrhage,</li> <li>large infarct volume in middle cerebral artery territory (e.g. &gt; 33 % hypodense area on CT),</li> <li>intracranial artery dissection.</li> </ul>		
	<ul><li>Relative:</li><li>clinical presentation suggestive of subarachnoid haemorrhage even if CT/MR is negative.</li></ul>		
Laboratory findings	Absolute: • blood sugar < 2.8 mmol/L or > 22.2 mmol/L, • platelets < 100,000/mm3, • INR > 1.4.		

# 5.4 Immunosuppressive and antimicrobial treatment

Inflammation of the arterial wall (arterial vasculitis) is an important cause and/or risk factor for the development of ischaemic stroke in the paediatric period (23,45). In some centres, patients receive immunosuppressive therapy for the treatment of the primary disease, in addition to antithrombotic therapy. Various studies found that the concurrent use of immunosuppressive therapy resulted in a better treatment outcome and prevented the progression of arterial stenosis and recurrence of ischaemic stroke (46-49). However, since the available data are still inadequate to prove with certainty the benefit of immunosuppressive treatment, the decision is currently individual, depending on the clinical picture (50). The treatment of IS associated with primary central nervous system vasculitis requires the cooperation of a paediatric rheumatologist. These patients are given in addition to antithrombotic and high-dose steroid therapy also a second immunosuppressive drug (e.g. cyclophosphamide) (51,52).

As a separate entity, we must mention VZV arteriopathy, where the presence of the virus in the liquor of individual patients can be demonstrated by the method of polymerase chain reaction (PCR). Such cases require additional treatment with intravenous acyclovir administered in consultation with an infectologist (49,53).

Another possible cause of vasculitis and secondary ischaemic events is the bacterium Borrelia burgdorferi, implicated in a small proportion of patients (0.3–1%) with proven Lyme disease. Early diagnosis and treatment are crucial for a good outcome of this rare but dangerous complication. The recommended medications are ceftriaxone, cefotaxime or penicillin G in intravenous form. Oral doxycycline is effective as well (54).

# 5.5 Neurosurgical interventions

In case of an extensive IS associated with impairment of consciousness, urgent brain imaging in the acute phase must be followed by immediate consultation with a neuroradiologist, vascular neurologist and neurosurgeon. Children with an extensive middle cerebral artery infarction may develop extensive cerebral oedema requiring decompressive craniectomy (55,56). Decompressive craniectomy is also necessary in individual patients with acute phase posterior fossa stroke, because of the evolving cerebral oedema and danger of herniation (20).

# 5.6 Treatment of patients with sickle cell anaemia (SA)

Although SA is a major cause of IS in children elsewhere in the world, we have treated no such cases in Slovenia so far. Emergency treatment with blood transfusion is advisable for all patients with known SA and acute neurological signs, to reduce the HbS rate below 30 % and increase the Hb level above 100-110 g/L. An exchange transfusion is usually necessary to achieve this goal. If exchange transfusion is not available within six hours after diagnosis, supplementary transfusion is necessary to raise the Hb level above 100 g/L and improve blood supply to the brain. Generally, SA patients must receive regular blood transfusions to maintain the Hb level above 90 g/L and HbS below 30 % (20).

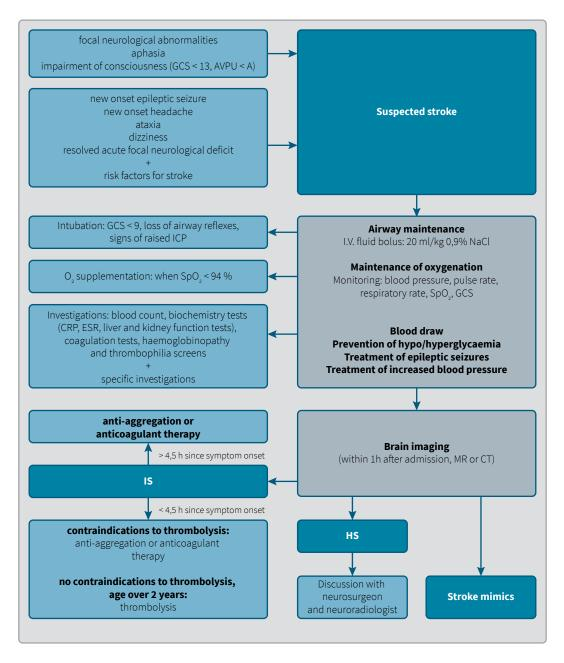

Figure1: Diagram of acute stroke management (20,29,30,55).

If MR is not available, CT can be performed, although it is less sensitive for ischaemic changes. When there are no visible abnormalities on CT but the clinical picture is suspicious for stroke, a MR scan should also be obtained. An intra-cranial haemorrhage visible on CT calls for immediate consultation with a neurosurgeon and a neuro-radiologist. In case of an extensive infarction in middle cerebral artery territory, a neurosurgeon should be consulted regarding the possibility of decompressive craniectomy.

Increased blood pressure is treated if thrombolysis is foreseen and the blood pressure level is > 15 % above the 95th percentile for the patient's age, or when signs of hypertensive encephalopathy or damage of other organs (heart, kidneys) are present.

Stroke mimics: migraine, CNS infection, epilepsy, poisoning, metabolic disorders, brain tumours, mental illness etc.

GCS – Glasgow Coma Scale, IKT – intrakranialni tlak

## 6 Prognosis

Although we currently have at our disposal different diagnostic methods for fast recognition of stroke, as well as established therapeutic procedures for the prevention or, at least, alleviation of its consequences, studies have shown that as many as two thirds of children who suffer a stroke will have various neurological problems throughout their life. The prognosis is worse in children with confirmed bilateral ischaemia and severe impairment of consciousness at the time of the ischaemic event. Among the various aetiologic factors of ischaemic stroke in the paediatric population, arteriopathy is most frequently associated with late neurological sequelae and carries the highest risk of stroke recurrence (57).

#### 7 Conclusion

With this article, we wish to raise physicians' awareness of the occurrence of stroke in the paediatric population and thereby increase the likelihood of its timely recognition and appropriate acute management. Fast diagnosis improves the success of treatment, which reduces the extent of brain tissue injury and the possibility of long-term neurological sequelae. The variable pathology and risk factors for IS in the paediatric period, along with the fact that this is a comparatively rare condition, make it essential for paediatric neurologists to cooperate with tertiary level specialists in different fields of paediatrics, including neuroradiologists, neurosurgeons and neurologists at the stroke centre.

#### Reference

- 1. Sacco RL, Kasner SE, Broderick JP, Caplan LR, Connors JJ, Culebras A, et al.; American Heart Association Stroke Council, Council on Cardiovascular Surgery and Anesthesia; Council on Cardiovascular Radiology and Intervention; Council on Cardiovascular and Stroke Nursing; Council on Epidemiology and Prevention; Council on Peripheral Vascular Disease; Council on Nutrition, Physical Activity and Metabolism. An updated definition of stroke for the 21st century: a statement for healthcare professionals from the American Heart Association/American Stroke Association. Stroke. 2013 Jul;44(7):2064–89.
- 2. Uchiyama S. The concept of acute cerebrovascular syndrome. Front Neurol Neurosci. 2014;33:11–8.
- 3. Swaiman KF, Ashwal S, Ferriero DM, Schor NF, Finkel RS, Gropman AL, et al. Swaiman's Pediatric Neurology. 6th ed. Edinbourgh: Elsevier; 2017.
- 4. Bruno CJ, Beslow LA, Witmer CM, Vossough A, Jordan LC, Zelonis S, et al. Haemorrhagic stroke in term and late preterm neonates. Arch Dis Child Fetal Neonatal Ed. 2014 Jan;99(1):F48–53.
- Fullerton HJ, Wu YW, Zhao S, Johnston SC. Risk of stroke in children: ethnic and gender disparities. Neurology. 2003 Jul;61(2):189–94.
- Dlamini N, Billinghurst L, Kirkham FJ. Cerebral venous sinus (sinovenous) thrombosis in children. Neurosurg Clin N Am. 2010 Jul;21(3):511–27.
- 7. Nelson KB. Perinatal ischemic stroke. Stroke. 2007 Feb;38(2 Suppl):742-5.
- Mallick AA, O'Callaghan FJ. The epidemiology of childhood stroke. Eur J Paediatr Neurol. 2010 May;14(3):197– 205.
- deVeber GA, Kirton A, Booth FA, Yager JY, Wirrell EC, Wood E, et al. Epidemiology and Outcomes of Arterial Ischemic Stroke in Children: The Canadian Pediatric Ischemic Stroke Registry. Pediatr Neurol. 2017 Apr;69:58–70.
- 10. Carey S, Wrogemann J, Booth FA, Rafay MF. Epidemiology, Clinical Presentation, and Prognosis of Posterior Circulation Ischemic Stroke in Children. Pediatr Neurol. 2017 Sep;74:41–50.
- 11. American Heart Association. Knowing No Bounds: Stroke in Infants, Children, and Youth. Hear Dis [cited 2017 Nov 7]. Available from: https://www.strokeassociation.org/idc/groups/heart-public/@wcm/@adv/ documents/downloadable/ucm\_302255.pdf
- 12. Mallick AA, Ganesan V, Kirkham FJ, Fallon P, Hedderly T, McShane T, et al. Diagnostic delays in paediatric stroke. J Neurol Neurosurg Psychiatry. 2015 Aug;86(8):917–21.
- 13. Gabis LV, Yangala R, Lenn NJ. Time lag to diagnosis of stroke in children. Pediatrics. 2002 Nov;110(5):924-8.
- 14. Braun KP, Rafay MF, Uiterwaal CS, Pontigon AM, DeVeber G. Mode of onset predicts etiological diagnosis of arterial ischemic stroke in children. Stroke. 2007 Feb;38(2):298–302.

- 15. McGlennan C, Ganesan V. Delays in investigation and management of acute arterial ischaemic stroke in children. Dev Med Child Neurol. 2008 Jul;50(7):537–40.
- 16. Rafay MF, Pontigon AM, Chiang J, Adams M, Jarvis DA, Silver F, et al. Delay to diagnosis in acute pediatric arterial ischemic stroke. Stroke. 2009 Jan;40(1):58–64.
- 17. Perkovič Benedik M, Podnar T. Odprto ovalno okno in ishemični možganskožilni dogodki neznanega vzroka pri otrocih [PhD Thesis]. Ljubljana; 2012.
- Shellhaas RA, Smith SE, O'Tool E, Licht DJ, Ichord RN. Mimics of childhood stroke: characteristics of a prospective cohort. Pediatrics. 2006 Aug;118(2):704–9.
- 19. Sevsek M, Stenko A, Trampuš Bakija A, Perkovič Benedik M, Kitanovski L, Rener-Primec Z. Dejavniki tveganja pri otrocih in mladostnikih z ishemično možgansko kapjo. In: Akutna možganska kap. 2010. p. 111–24.
- 20. Royal College of Paediatric and Child Health. Stroke in Childhood. Clinical guideline for diagnosis, management and rehabilitation [citirano 2017 Nov 5]. Available from: https://www.rcpch.ac.uk/stroke-guideline
- Mallick AA, Ganesan V, Kirkham FJ, Fallon P, Hedderly T, McShane T, et al. Childhood arterial ischaemic stroke incidence, presenting features, and risk factors: a prospective population-based study. Lancet Neurol. 2014 Jan;13(1):35–43.
- 22. Benedik MP, Zaletel M, Meglic NP, Podnar T. A right-to-left shunt in children with arterial ischaemic stroke. Arch Dis Child. 2011 May;96(5):461–7.
- 23. Perkovič Benedik M, Rener Primec Z, Avčin T. Primarni vaskulitis osrednjega živčnega sistema v otroškem obdobju. In: Izbrana poglavja iz pediatrije. Ljubljana: Medicinska fakulteta; 2008. p. 283–90.
- 24. Rener Primec Z, Župančič N. Možganska kap pri otrocih. In: Akutna možganska kap II: učbenik za zdravnike in zdravstvene delavce. 2007. p. 23–34.
- 25. Rener Primec Z. Cerebrovaskularne bolezni. Med Razgl. 1998;37(4):390-8.
- 26. Rivkin MJ, deVeber G, Ichord RN, Kirton A, Chan AK, Hovinga CA, et al. Thrombolysis in pediatric stroke study. Stroke. 2015 Mar;46(3):880–5.
- 27. Ladner TR, Mahdi J, Gindville MC, Gordon A, Harris ZL, Crossman K, et al. Pediatric Acute Stroke Protocol Activation in a Children's Hospital Emergency Department. Stroke. 2015 Aug;46(8):2328–31.
- 28. Švigelj V. Možganska kap [citirano 2017 Dec 20]. Available from: http://www.viktorsvigelj.si/splosni\_nasveti. php/mozganska\_kap.html
- 29. Steinlin M, Mackay MT. Emergency management of ischemic stroke in children. Curr Treat Options Neurol. 2015 May;17(5):349.
- Mirsky DM, Beslow LA, Amlie-Lefond C, Krishnan P, Laughlin S, Lee S, et al.; International Paediatric Stroke Study Neuroimaging Consortium and the Paediatric Stroke Neuroimaging Consortium. Pathways for Neuroimaging of Childhood Stroke. Pediatr Neurol. 2017 Apr;69:11–23.
- 31. Yock-Corrales A, Mackay MT, Mosley I, Maixner W, Babl FE. Acute childhood arterial ischemic and hemorrhagic stroke in the emergency department. Ann Emerg Med. 2011 Aug;58(2):156–63.
- 32. Husson B, Lasjaunias P. Radiological approach to disorders of arterial brain vessels associated with childhood arterial stroke-a comparison between MRA and contrast angiography. Pediatr Radiol. 2004 Jan;34(1):10–5.
- 33. Jung S, Gilgen M, Slotboom J, El-Koussy M, Zubler C, Kiefer C, et al. Factors that determine penumbral tissue loss in acute ischaemic stroke. Brain. 2013 Dec;136(Pt 12):3554–60.
- Dieleman N, van der Kolk AG, Zwanenburg JJ, Harteveld AA, Biessels GJ, Luijten PR, et al. Imaging intracranial vessel wall pathology with magnetic resonance imaging: current prospects and future directions. Circulation. 2014 Jul;130(2):192–201.
- 35. Wouters A, Lemmens R, Dupont P, Thijs V. Wake-up stroke and stroke of unknown onset: a critical review. Front Neurol. 2014 Aug;5:153.
- 36. Rener-Primec Z, Švigelj V, Vesel S, Lovrič D, Škofljanec A. Safe use of alteplase in a 10 months old infant with cardio-embolic stroke. Eur J Paediatr Neurol. 2013 Sep;17(5):522–5.
- 37. Bernard TJ, Rivkin MJ, Scholz K, deVeber G, Kirton A, Gill JC, et al.; Thrombolysis in Pediatric Stroke Study. Emergence of the primary pediatric stroke center: impact of the thrombolysis in pediatric stroke trial. Stroke. 2014 Jul;45(7):2018–23.
- 38. Amlie-Lefond C, Chan AK, Kirton A, deVeber G, Hovinga CA, Ichord R, et al.; Thrombolysis in Pediatric Stroke (TIPS) Investigators. Thrombolysis in acute childhood stroke: design and challenges of the thrombolysis in pediatric stroke clinical trial. Neuroepidemiology. 2009;32(4):279–86.
- 39. Monagle P, Chan AK, Goldenberg NA, Ichord RN, Journeycake JM, Nowak-Göttl U, et al. Antithrombotic therapy in neonates and children: Antithrombotic Therapy and Prevention of Thrombosis, 9th ed: American College of Chest Physicians Evidence-Based Clinical Practice Guidelines. Chest. 2012 Feb;141(2 Suppl):e737S–801S.
- 40. Rivkin MJ, Bernard TJ, Dowling MM, Amlie-Lefond C. Guidelines for Urgent Management of Stroke in Children. Pediatr Neurol. 2016 Mar;56:8–17.
- 41. Fugate JE, Rabinstein AA. Absolute and Relative Contraindications to IV rt-PA for Acute Ischemic Stroke. Neurohospitalist. 2015 Jul;5(3):110–21.
- Furlan AJ. Endovascular Therapy for Stroke It's about Time. N Engl J Med [citied 2017 Nov 16]. Available from: http://www.nejm.org/doi/abs/10.1056/NEJMe1503217%5Cnpapers3://publication/doi/10.1056/NE-JMe1503217
- 43. Roach ES, Golomb MR, Adams R, Biller J, Daniels S, Deveber G, et al.; American Heart Association Stroke Council; Council on Cardiovascular Disease in the Young. Management of stroke in infants and children: a

scientific statement from a Special Writing Group of the American Heart Association Stroke Council and the Council on Cardiovascular Disease in the Young. Stroke. 2008 Sep;39(9):2644–91.

- 44. Benedik MP, Zaletel M, Meglic NP, Podnar T. A right-to-left shunt in children with arterial ischaemic stroke. Arch Dis Child. 2011 May;96(5):461–7.
- 45. Perkovič Benedik M, Rener Primec Z, Krajnc N, Pečarič Meglič N, Župančič N. Primary CNS angiitis a rare cause of stroke in children, remains diagnostic and therapeutic challenge. Eur J Paediatr Neurol. 2009;•••:13.
- 46. Braun KP, Bulder MM, Chabrier S, Kirkham FJ, Uiterwaal CS, Tardieu M, et al. The course and outcome of unilateral intracranial arteriopathy in 79 children with ischaemic stroke. Brain. 2009 Feb;132(Pt 2):544–57.
- Amlie-Lefond C, Fullerton HJ. Rashes, sniffles, and stroke: a role for infection in ischemic stroke of childhood. Infect Disord Drug Targets. 2010 Apr;10(2):67–75.
- Eleftheriou D, Ganesan V, Hong Y, Klein NJ, Brogan PA. Endothelial injury in childhood stroke with cerebral arteriopathy: a cross-sectional study. Neurology. 2012 Nov;79(21):2089–96.
- 49. Edwards HB, Mallick AA, O'Callaghan FJ. Immunotherapy for arterial ischaemic stroke in childhood: a systematic review. Arch Dis Child. 2017 May;102(5):410–5.
- 50. Rener Primec Z, Kitanovski L, Perkovič Benedik M. Early relapse of arterial ischemic stroke in children and adolescents should be prevented. Eur J Paediatr Neurol. 2011;15:S85.
- 51. Bernard TJ, Fenton LZ, Ápkon SD, Boada R, Wilkening GN, Wilkinson CC, et al. Biomarkers of hypercoagulability and inflammation in childhood-onset arterial ischemic stroke. J Pediatr. 2010 Apr;156(4):651–6.
- 52. Benseler S, Pohl D. Childhood central nervous system vasculitis. Handb Clin Neurol. 2013;112:1065–78.
- 53. Miravet E, Danchaivijitr N, Basu H, Saunders DE, Ganesan V. Clinical and radiological features of childhood cerebral infarction following varicella zoster virus infection. Dev Med Child Neurol. 2007 Jun;49(6):417–22.
- 54. Back T, Grünig S. Neuroborreliosis-associated cerebral vasculitis—an update. Neurol Psychiatry Brain Res. 2016;22(3–4):162–6.
- 55. Shah S, Murthy SB, Whitehead WE, Jea A, Nassif LM. Decompressive hemicraniectomy in pediatric patients with malignant middle cerebral artery infarction: case series and review of the literature. World Neurosurg. 2013 Jul-Aug;80(1-2):126–33.
- 56. Smith SE, Kirkham FJ, Deveber G, Millman G, Dirks PB, Wirrell E, et al. Outcome following decompressive craniectomy for malignant middle cerebral artery infarction in children. Dev Med Child Neurol. 2011 Jan;53(1):29–33.
- 57. Goldenberg NA, Bernard TJ, Fullerton HJ, Gordon A, deVeber G; International Pediatric Stroke Study Group. Antithrombotic treatments, outcomes, and prognostic factors in acute childhood-onset arterial ischaemic stroke: a multicentre, observational, cohort study. Lancet Neurol. 2009 Dec;8(12):1120–7.